Thrombotic Vasculopathy

Pearls



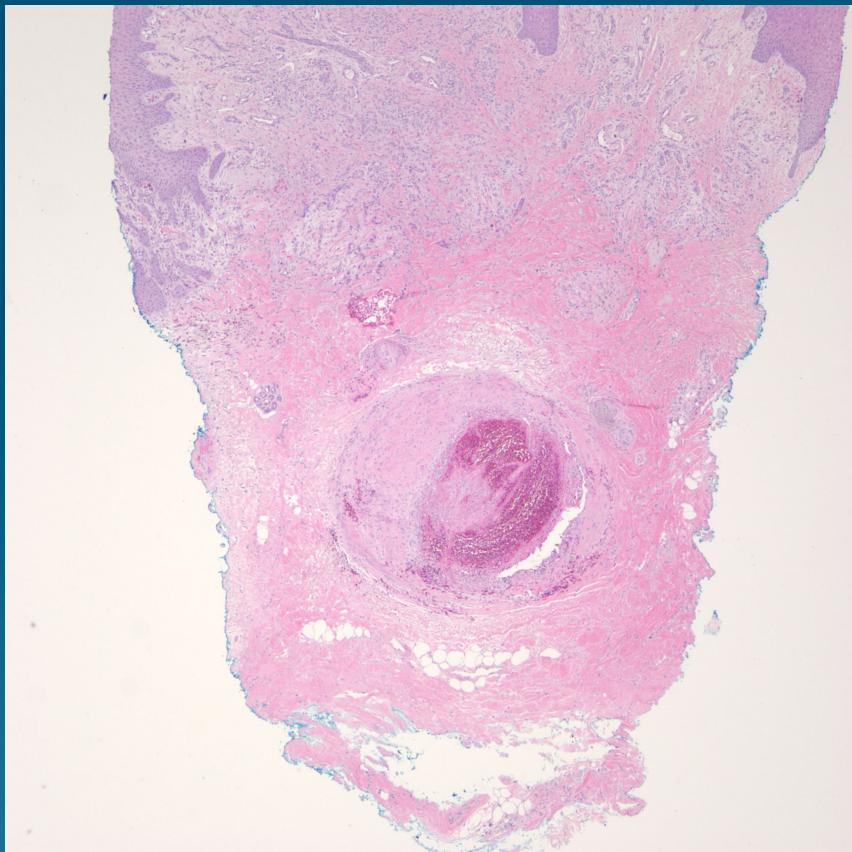

- Must recognize vessel architecture, could use elastic stain to confirm
- May be accompanied with vascular malformation
- Rule out primary vasculitis